MD MUZAFFAR ALIKHAN

05/10/2020 10:33:45

62 Years Male

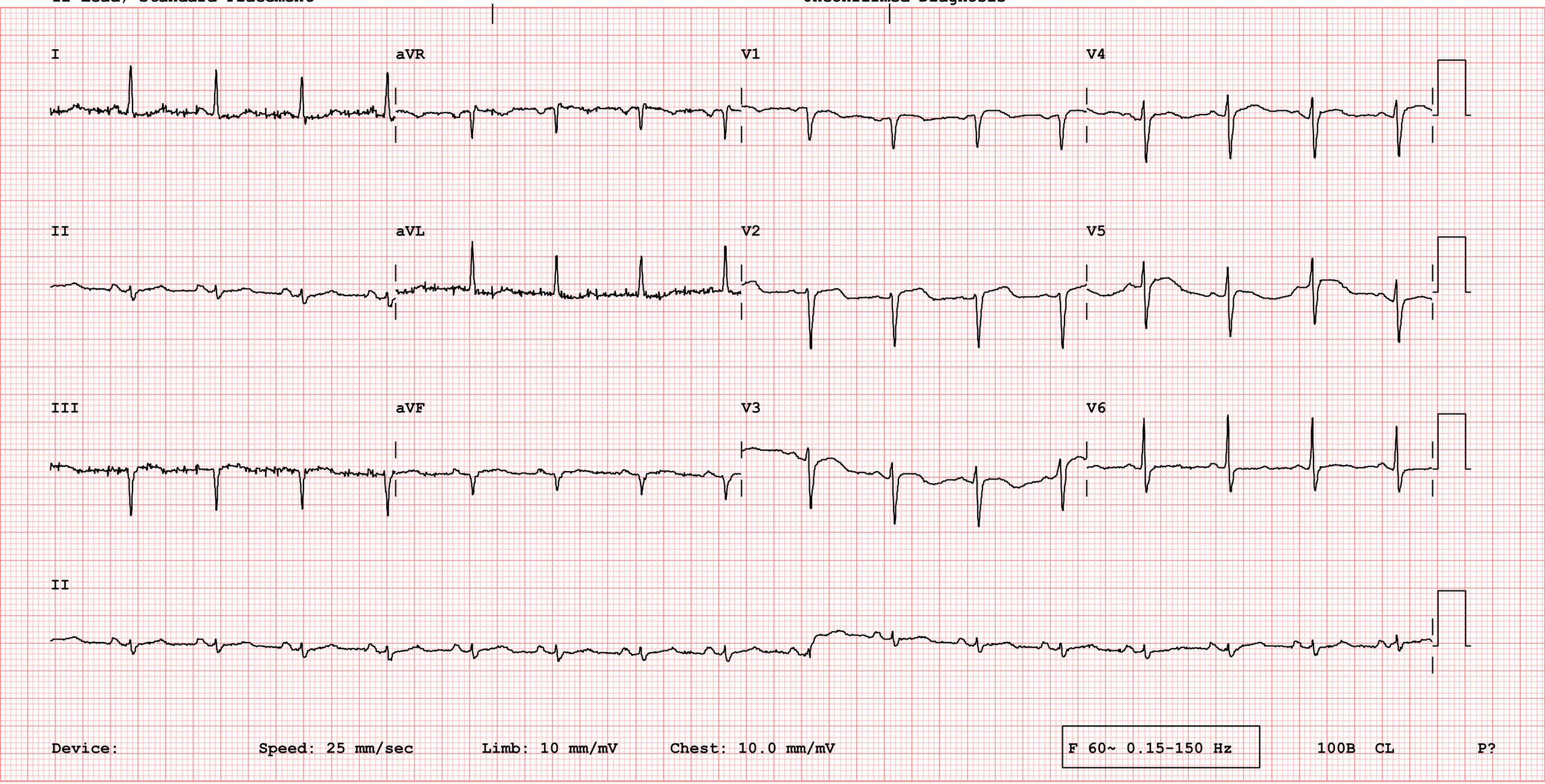
SRINIVASA HEART CENTRE,HNK,WGL.

Rate	98	. SINUS RHYTHM	normal P axis, V-rate 50- 99
RR	612	. ABNORMAL R-WAVE PROGRESSION, LATE TRANSITION	QRS area<0 in V5/V6
PR	127	. INFERIOR INFARCT, OLD	Q >35mS, II III aVF
QRSD	81	. BORDERLINE ST ELEVATION, ANTEROLATERAL LEADS	ST >0.06mV, I aVL V2-V6
QT	325		
QTcB	415		
QTcF	383		
--AXIS--			
P	42		
QRS	-36		
T	43		

- ABNORMAL ECG -

12 Lead; Standard Placement

Unconfirmed Diagnosis



Device: Speed: 25 mm/sec Limb: 10 mm/mV Chest: 10.0 mm/mV F 60~ 0.15-150 Hz 100B CL P?